

GUIDELINE

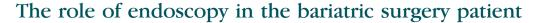

This is one of a series of statements discussing the use of GI endoscopy in common clinical situations. The Standards of Practice Committee of the American Society for Gastrointestinal Endoscopy (ASGE) prepared this text in conjunction with representatives from the Society of Gastrointestinal and Endoscopic Surgeons (SAGES) and the American Society for Metabolic and Bariatric Surgery (ASMBS). In preparing this document, MEDLINE and PubMed databases were used to search for publications between January 1980 and December 2013 pertaining to this topic by using the key words "bariatric surgery" and "endoscopy." The search was supplemented by accessing the "related articles" feature of PubMed with articles identified on MEDLINE and PubMed as the references. Additional references were obtained from the bibliographies of the identified articles and from recommendations of expert consultants. When few or no data were available from well-designed prospective trials, emphasis was given to results from large series and reports from recognized experts. Weaker recommendations are indicated by phrases such as "We suggest...," whereas stronger recommendations are stated as "We recommend...." The strength of individual recommendations was based on both the aggregate evidence quality (Table 1)¹ and an assessment of the anticipated benefits and harms.

ASGE position statements for appropriate use of endoscopy are based on a critical review of the available data and expert consensus at the time that the documents are drafted. Further controlled clinical studies may be needed to clarify aspects of this document. This document may be revised as necessary to account for changes in technology, new data, or other aspects of clinical practice and is solely intended to be an educational device to provide information that may assist endoscopists in providing care to patients. This document is not a rule and should not be construed as establishing a legal standard of care or as encouraging, advocating, requiring, or discouraging any particular treatment. Clinical decisions in any particular case involve a complex analysis of the patient's condition and available courses of action. Therefore, clinical considerations may lead an endoscop-

http://dx.doi.org/10.1016/j.gie.2014.09.044

ist to take a course of action that varies from the recommendations and suggestions proposed in this document.

ASMBS

INTRODUCTION

This document is an update of the 2008 publication entitled "The Role of Endoscopy in the Bariatric Surgery Patient."² The purpose of this document is to update endoscopists on the utility of endoscopy in the management of patients considering bariatric surgery and those who have undergone a bariatric procedure. A recent ASGE technology publication discussed current bariatric endoluminal techniques.³ Body mass index (BMI) is calculated as weight/height² (kg/m²) and is commonly used to classify adults as overweight (BMI 25.0-29.9) and obese (BMI \geq 30.0). In 2010, 68% of adults older than 20 years of in the United States were overweight or obese, 36% were frankly obese, and 6% had a BMI \geq 40.⁴ By 2030, 40% of the United States population is expected to be obese.⁵ Obesity is associated with an increased risk of morbidity and mortality.⁶⁻¹¹ In recognition of these risks and the evidence of risk reduction associated with weight loss,¹²⁻¹⁴ bariatric surgery is endorsed as an appropriate therapy in carefully selected individuals with severe obesity (BMI \geq 40 or those with a BMI \geq 30 and serious comorbid conditions) when dietary, behavioral, and pharmacotherapy interventions have failed.^{15,16}

Bariatric surgery in appropriately selected patients results in a significant and durable weight loss and an improvement in weight-related comorbidities. Bariatric procedures cause weight loss via gastric volume restriction or malabsorption or through a combination of the 2 and their associated hormonal changes (Table 2, Figs. 1-3). For the purposes of this document, surgical descriptors such as restrictive and malabsorptive are used; however, these terms may be overly simplistic and likely do not encompass the complete physiological effects of bariatric surgery. Behavioral modification, learned through counseling and education, is also an important component for the long-term success of any weight loss intervention. This is 1 important reason why surgical and endoscopic weight loss procedures should be offered only as components of a multidisciplinary weight management team approach. Historically, the most commonly used restrictive bariatric surgical procedure was the laparoscopic adjustable gastric band (LAGB); however, in the modern era, sleeve gastrectomy (SG) has supplanted LAGB in this regard. Vertical banded gastroplasty (VBG) was popular in

Copyright © 2015 by the American Society for Gastrointestinal Endoscopy, the American Society of Metabolic and Bariatric Surgery, and the Society of American Gastrointestinal and Endoscopic Surgeons 0016-5107/\$36.00

Quality of evidence	Definition	Symbol
High quality	Further research is very unlikely to change our confidence in the estimate of effect	$\oplus \oplus \oplus \oplus$
Moderate quality	Further research is likely to have an important impact on our confidence in the estimate of effect and may change the estimate	⊕⊕⊕⊖
Low quality	Further research is very likely to have an important impact on our confidence in the estimate of effect and is likely to change the estimate	⊕⊕○○
Very low quality	Any estimate of effect is very uncertain	0000

TABLE 2. Mechanism of weight loss for common obesity surgeries		
Procedure	Mechanism	
Laparoscopic adjustable gastric band	Restrictive	
Vertical banded gastroplasty	Restrictive	
Sleeve gastrectomy	Restrictive; hormonal alteration	
Sleeve gastrectomy with duodenal switch/ biliopancreatic diversion	Restrictive/maldigestive; hormonal alteration	
Roux-en-Y gastrojejunal bypass	Restrictive/maldigestive; hormonal alteration	

the early to mid-1980s, but it is no longer routinely used. SG is an effective restrictive-type bariatric operation, which is also associated with gut peptide alterations, and when converted to duodenal switch and biliopancreatic diversion, the result becomes both restrictive and malabsorptive. The Roux-en-Y gastrojejunal bypass (RYGB) is also both restrictive and malabsorptive. A thorough discussion of hormonal changes induced by these various weight loss interventions is beyond the scope of this document. It is useful, however, to understand the anatomic alterations created by these operations as they pertain to the mechanisms for weight loss, expected adverse events, and considerations for endoscopic evaluation. Baron and Feitoza¹⁷ published a review of endoscopy in patients

1064 GASTROINTESTINAL ENDOSCOPY Volume 81, No. 5 : 2015

with postsurgical anatomy, including information on the equipment needed for successful completion of diagnostic and therapeutic procedures and tips on accessing distant or excluded portions of the GI tract in patients who have undergone RYGB. A central tenet surrounding the practice of endoscopy in patients before or after bariatric surgery is the need for close consultation or coordination with the surgeon/surgical team by the endoscopist if the endoscopist is not part of the bariatric surgery team.

PREOPERATIVE ENDOSCOPIC EVALUATION OF THE BARIATRIC SURGERY PATIENT

Preoperative endoscopy with EGD can identify patients with asymptomatic anatomic findings that may alter surgical planning. Patients with symptoms of GERD, such as heartburn, regurgitation, dysphagia, or any postprandial symptoms that suggest a foregut pathology and/or who chronically use antisecretory medications, should have an upper GI endoscopic evaluation before bariatric surgery.¹⁸ Multiple published studies have demonstrated that routine EGD before surgery can identify a variety of conditions including hiatal hernia, esophagitis, ulcers, and tumors.^{19,20} Although the majority of patients with abnormalities in these studies were asymptomatic, endoscopic findings resulted in an alteration of the surgical approach or delay in surgery ranging from less than 1% to 9% of patients.¹⁹⁻²² A barium contrast study may be a useful alternative as it can provide information complementary to endoscopy.²³ The presence of a hiatal hernia and endoscopic signs of reflux esophagitis represent a relative contraindication to SG because of an increased risk of the development of de novo GERD-type symptoms and esophageal mucosa injury after SG. Surgeons advocate hiatal hernia reduction and crural closure in patients with hiatal hernia undergoing any weight loss operation.²⁴ It is useful for surgeons planning weight loss interventions to know the measured size of any hiatal hernia, reported in centimeters, both as the length of the hernia and the gap between the diaphragmatic crura, with the latter measurement obtained via intraoperative endoscopy.

Helicobacter pylori infection is present in 23% to 70% of patients scheduled for bariatric surgery.^{25,26} There are conflicting data for preoperative testing and treatment of *H pylori* with respect to related surgical outcomes, and additional studies are needed. A retrospective study of 260 patients who underwent RYGB found *H pylori* infection at more than twice the rate among the 7% of patients in whom marginal ulcers subsequently developed (32% vs 12%, *P* = .02).²⁷ Another retrospective study of 183 patients evaluating the benefits of preoperative screening and treatment of *H pylori* at more than the unscreened/untreated group (5% vs 0%; *P* = .09).²⁸ However, a study of 422 patients who underwent laparoscopic RYGB demonstrated that the presence of *H pylori* was not associated with an increased risk of marginal ulcers

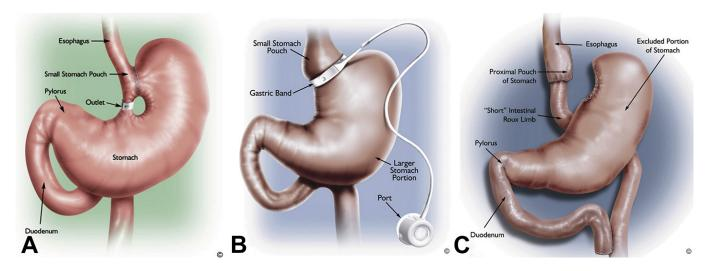

Figure 1. Illustrations of various weight loss operations. A, Vertical banded gastroplasty. B, Laparoscopic adjustable gastric band. C, Roux-en-Y gastrojejunal bypass (courtesy Ethicon Endo-Surgery, Inc).

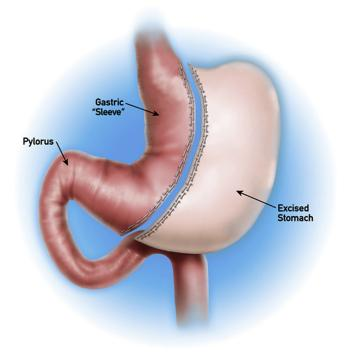

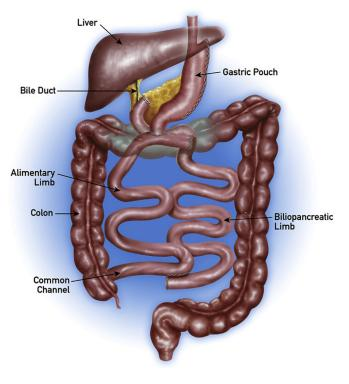

Figure 2. Illustration of sleeve gastrectomy (courtesy of Ethicon Endo-Surgery, Inc).

or pouch gastritis.²⁹ Another study involving 682 patients undergoing laparoscopic SG failed to demonstrate an association between *H pylori* status and postoperative adverse events.³⁰ Therefore, testing and eradication of *H pylori* before bariatric surgery should be individualized.

POSTOPERATIVE ENDOSCOPIC EVALUATION OF THE BARIATRIC SURGERY PATIENT

General principles

When considering endoscopy in the post-bariatric surgery patient, the endoscopist should review pertinent

Figure 3. Illustration of duodenal switch/biliopancreatic diversion (courtesy Ethicon Endo-Surgery, Inc).

operative notes and previous imaging studies (both preoperative and postoperative) and must understand the expected anatomy, including the presence of altered gastric anatomy and the extent of resection and length of surgically created intestinal limbs. Direct communication with the bariatric surgeon is advisable. The choice of endoscope will depend on the indication for endoscopy and the need for intubation of the excluded limb or for therapeutic intervention. In patients who are in the early (<4 weeks) postoperative period, air insufflation may have potentially detrimental effects in the presence of leaks or tenuous anastomoses. Carbon dioxide insufflation may be useful as its rapid absorption may prevent persistent distention of excluded portions of the GI tract. If there is suspicion of a leak, the endoscopist should consider water-soluble contrast radiography as an initial diagnostic test.

The expected endoscopic findings after RYGB include a normal esophagus and gastroesophageal junction. Generally, surgeons strive to create a small gastric pouch, often too small to permit safe retroflexion; this maneuver is not recommended in this setting. Pouch length and width, stoma size, and the presence of visible suture material are information that bariatric surgeons often find useful and should routinely be included in endoscopy reports. Special care should be taken to examine the gastric pouch, the suture line, and the jejunal mucosa for fistulae and ulcerations. The anastomosis is generally 14 to 16 mm in diameter. Bevond the anastomosis, a blind limb is often visible alongside the efferent jejunal limb. The length of this blind afferent limb segment is also important to document, as excessively long blind pouch limbs at the gastrojejunostomy may be a cause of postprandial pain. The jejunojejunal anastomosis sometimes can be reached with an upper endoscope, depending on the length of the Roux limb. The distal or excluded stomach usually cannot be visualized without using a deep enteroscopy technique such as balloon-assisted enteroscopy. When gastrogastric fistulization has occurred, the gastric remnant sometimes may be amenable to inspection through the fistula.

VBG produces a gastric pouch similar in appearance to RYGB, although typically it is longer. The banded stoma is generally 10 to 12 mm in diameter, and once traversed, the distal stomach and duodenum can be visualized. Retroflexion provides a view of the excluded proximal stomach. Dilation of the stoma is contraindicated as it is encircled with prosthetic mesh or other inflexible material. This is also true for other "banded" bariatric procedures (banded sleeve and bypass) in which there is a contraindication to dilation.

LAGB produces a variable amount of extrinsic circumferential compression on the proximal stomach that is evident on upper endoscopy. The endoscopist should assess for pouch dilation or band slippage as well as the presence of band erosion through the gastric wall.³¹ If any portion of the band itself can be seen endoscopically, usually as a white glistening material, erosion has occurred, and the bariatric surgeon should be consulted. Dilation of the banded area is contraindicated.

In SG, a long staple line is encountered in place of the greater curvature of the stomach. Careful inspection of the entire staple line is recommended in all cases, and retro-flexion is relatively contraindicated.

Indications for endoscopy in the post-bariatric surgery patient

Symptoms. Nausea, vomiting, and abdominal pain are among the most commonly encountered symptoms after bariatric surgery. Symptoms are frequently associated

with dietary nonadherence with regard to volume and type of foods eaten, rapid ingestion, or inadequate chewing. Patients with persistent symptoms despite counseling and behavior modification should be evaluated with a careful social (especially smoking) and dietary history in conjunction with upper endoscopy, as these symptoms may indicate the development of marginal ulcers, gastrogastric fistulae, postsurgical GERD, hiatal hernia, erosion of the device, and partial or complete anastomotic obstruction. If there is a suspicion of leaks or fistulae, water-soluble contrast radiography is sometimes a more appropriate initial test to consider than endoscopy.³² Patient history may be helpful in differentiating the etiology of pain and guiding the type of investigation. Nausea, vomiting, abdominal distention, and bloating alone or in conjunction with abdominal pain can suggest an obstructive cause such as stricture, internal hernia, and bezoar, but may also be symptoms of dumping syndrome or gastric dysmotility. Finally, dysphagia can result from esophageal dysmotility, a fully expanded band, or gastrojejunal anastomotic stenosis. In 1 study, 62% of patients presenting with persistent nausea and vomiting and 30% of those presenting with abdominal pain or dyspepsia after RYGB had significant findings on upper endoscopy including marginal ulcers, stomal stenosis, and staple line dehiscence.³³

GERD

Obesity itself is a risk factor for GERD, which is present in 30% to 60% of patients undergoing bariatric surgery.³⁴⁻³⁷ The effects of bariatric interventions on GERD appear to be variable. Gastric banding and RYGB have been shown in multiple series to reduce GERD symptoms at rates that approach or exceed 90%.³⁵⁻³⁷ Other studies have reported that some patients experience increased symptoms after surgery,^{38,39} and in 1 study, endoscopic evidence of reflux esophagitis was present in as many as 56% of patients after LAGB placement.⁴⁰ Postoperative GERD may be related to gastrojejunal anastomotic stenosis. Reflux symptoms may be worsened in patients who have undergone SG⁴¹; RYGB generally is considered a better operative choice for patients with significant preoperative diagnosis of GERD.

Postoperative GERD symptoms should be managed as in nonbypass patients.⁴² Endoscopy should be considered to rule out inciting factors such as obstruction of the gastrojejunal anastomosis, increased pouch size, and distal limb obstruction and for the evaluation of symptoms refractory to medical therapy. Reflux symptoms and/or regurgitation in patients after LAGB might indicate an inappropriately tight or overfilled band, and these patients should be referred to their surgeon for additional management.

Dumping syndrome

Dumping syndrome is caused by the rapid emptying of osmotically active stomach contents, such as simple carbohydrates and other calorie-dense materials, into the small bowel. It is typically experienced by patients who have undergone a procedure with a malabsorptive component (eg, RYGB, duodenal switch) and does not occur after VBG and LAGB. Symptoms occur postprandially and include tachycardia, palpitations, diaphoresis, flushing, diarrhea, nausea, and vomiting. The mechanism may be related to rapid fluid shifts, release of vasoactive peptides, and fluctuations in serum glucose. The true incidence in post–bariatric surgery patients is unknown, but has been reported to be 14% in a meta-analysis of 62 studies,⁴³ whereas individual studies have reported rates as high as 45% to 70%.^{44,45} The diagnosis of dumping syndrome is based on clinical presentation, but endoscopy may be considered to exclude other causes.⁴⁶

Diarrhea and nutritional deficiencies

Some bariatric procedures are designed to cause intestinal malabsorption. A full description of the nutritional issues in these patients is beyond the scope of this document. The incidence of diarrhea after nonmalabsorptive bariatric operations has not been quantified. Endoscopic evaluation for symptoms of diarrhea or nutritional deficiencies should only be pursued if there is a suspicion of small-bowel mucosal disease as a cause for diarrhea. The role of endoscopy in the evaluation of diarrhea has been reviewed in a separate ASGE document.⁴⁷ Bacterial overgrowth can also occur because of blind loop syndrome and/or dysmotility and is occasionally seen associated with procedures in which long limbs of intestine are bypassed, leaving the patient with long biliopancreatic limbs. Bacterial overgrowth should be considered in patients experiencing abdominal bloating or discomfort with or without abrupt changes in bowel movement frequency from their postoperative baseline.

BAND SLIPPAGE AND EROSION

Band erosion into the gastric lumen can occur after LAGB in 2% to 4% of cases^{48,49} and band slippage at a rate of 8%.⁵⁰ With increased surgeon experience, the rates of band erosion and slippage decrease.⁴⁹ A recent meta-analysis of 19 large studies (at least 500 patients) followed for a minimum of 2 years estimated the rates of slippage and erosion to be 5% and 1%, respectively.⁵¹ Band erosion may be asymptomatic or can produce abdominal pain, nausea, vomiting, abdominal access port site infection, increased food intake or weight gain, or GI bleeding. Chronic band slippage may present with weight gain, increasing reflux symptoms, dysphagia, or abdominal pain. Endoscopic findings of chronic band slippage may include enlarged pouch size and reflux esophagitis, gastritis, or ulcers. In severe cases, acute band slippage can lead to gastric necrosis and can be life-threatening.^{52,53} In patients with VBG and LAGB, endoscopic removal of polypropylene mesh erosion and control tubing has been reported.54-56

MARGINAL ULCERS

Marginal ulcers can occur at any time after RYGB surgery and present with abdominal pain, bleeding, or nausea, although they may be asymptomatic.^{57,58} The incidence of marginal ulcer after RYGB is estimated to range from 0.6% to 36%.^{33,57,58} Ulcers occur at the gastrojejunal anastomosis, usually on the intestinal side, and are thought to arise as the result of a number of factors including local ischemia, staple line disruption, effects of acid on exposed intestinal mucosa, and the presence of luminally exposed staples or suture material.⁵⁹ Factors that increase the risk of marginal ulcers include gastrogastric fistula, *H pylori*, smoking, diabetes, excessive gastric pouch length, and the use of nonsteroidal anti-inflammatory drugs.^{33,57,59} The use of proton pump inhibitors was found in 1 study to be associated with a decreased risk of marginal ulcers.³³

FISTULAE AND LEAKS

Gastric leaks and gastrogastric fistulae are potentially serious adverse events of weight loss surgery and occur in 1% to 6% of patients.⁶⁰⁻⁶³ Extraluminal gastric leaks can result in cutaneous fistulae, peritonitis, abscess, sepsis, organ failure, and death.⁶⁴ Clinical manifestations include tachycardia, fever, nausea, vomiting, and flank, abdominal, or chest pain. Most gastric bypass leaks occur at the gastrojejunal anastomosis with nearly all others occurring in the remnant (excluded) stomach. Leaks from the jejunojejunal anastomosis are uncommon but do occur and usually require reoperation. Most leaks associated with SG are distributed along the staple line with the majority occurring near the cardia. Upper GI contrast studies or CT usually permit the diagnosis of postoperative extraluminal leaks, although the false negative rate has been reported to be as high as 30%.⁶⁵ After discussion with surgical colleagues, endoscopy can be considered in the early postoperative period (within 30 days) if the patient is clinically stable and there is uncertainty about the diagnosis or if there is a planned endoscopic intervention.^{66,67} Endoscopy in this clinical scenario should be reserved for centers with experience in the endoscopic treatment of postoperative adverse events and in coordination with surgeons experienced in the care of patients with bariatric surgery adverse events. The use of carbon dioxide may be preferable to room air for insufflation. Fibrin glue injection, placement of clips, or insertion of fully covered self-expandable metal stents (SEMSs) have been used successfully to seal postoperative leaks in some patients.68,69

Chronic gastrogastric fistulae may be found in the presence of marginal ulcers, and patients may present with nausea, vomiting, heartburn, epigastric pain, and weight gain. An upper GI contrast study is sensitive for their detection. Fistulae can be visualized endoscopically, but this requires careful inspection and familiarity with their appearance. Endoscopic therapies for postoperative fistulae have been performed by using fibrin glue injection^{70,71} or SEMSs with varied results.⁷²⁻⁷⁴ Case reports and small case series indicate fistula closure may also be achieved by using various combinations of mucosal ablation, glue or fibrin plugs, application of endoscopic clips, placement of SEMSs, and endoscopic suture placement.^{67,75,76} Endoscopic therapies should be coordinated with the bariatric surgery team in the event that such endoscopic treatments are not provided directly by the surgeon as these therapies are not uniformly successful and often serve as a bridge to stabilize the patient for eventual operation.

STOMAL STENOSIS

Gastrojejunal stomas are generally between 14 and 16 mm in diameter to maximize the restrictive nature of a bariatric operation. Anastomotic strictures, defined as anastomoses that are <10 mm in diameter, are a common adverse event of RYGB, occurring in 3% to 28% of patients.⁷⁷⁻⁸⁰ The occurrence of gastrojejunal strictures may be associated with marginal ulcers. Patients with anastomotic strictures generally present with nausea, vomiting, or dysphagia, usually within the first year after surgery. Stenosis can be identified by contrast radiography, but direct endoscopic visualization is preferred because of its high sensitivity.⁷⁸ In addition, marginal ulceration can be identified, and stricture dilation of strictures can be performed.

Endoscopic dilation of anastomotic strictures can be performed safely and effectively by using through-thescope balloon dilators and wire-guided bougie dilators, although the former is preferred by bariatric surgeons.^{81,82} Gradual dilation over multiple sessions may reduce the risk of perforation.⁸³ Even with multiple sessions, some stenoses cannot be adequately dilated endoscopically, and reoperation is needed.⁸⁴ There is ongoing controversy whether stoma size is associated with weight regain or efficiency of weight loss, and although there is little evidence to support concern, some authors caution against dilation to a diameter >15 mm. However, in 1 study, dilation to at least 15 mm was not associated with weight regain and was associated with a reduced need for repeat procedures.⁸² The perforation rate of balloon dilation of RYGB strictures is estimated to be 2% to 5%.85,86

It is important to recognize that in patients with RYGB, the Roux limb can be delivered to the upper abdomen to connect with the gastric pouch in an antecolic fashion, (in front of the transverse colon) or through a retrocolic tunnel created in the transverse mesocolon. If the retrocolic tunnel is created too tightly or postoperative stricturing occurs, this limb can be narrowed, leading to obstructive symptoms.⁸⁴ Endoscopically, the gastrojejunal anastomosis will be normal, but the jejunum beyond the anastomosis will be dilated to the point where it traverses

the mesentery where luminal narrowing may be seen. Because the risk of perforation is high, dilation in this location is not advised.⁸⁵ Review of the operative notes and communication with the operating surgeon are helpful in determining which type of limb delivery was used.

Luminal gastric stenosis after SG may be amenable to endoscopic management, particularly if short segments are involved, but long stenoses may require seromyotomy or other options such as revision to gastric bypass.⁸⁶

FOREIGN BODY MATERIAL

Staples and suture material are common findings at endoscopy in patients who have undergone GI surgery, but in patients after RYGB, remnant surgical material may contribute to marginal ulcers, stomal stenosis, unexplained abdominal pain, and dysphagia.^{87,88} Removal of material by using forceps or endoscopic scissors has improved symptoms in as many as 87% of patients undergoing endoscopy.⁸⁸ Removal of material should only be considered after maturation of the anastomosis. Use of a dual-lumen endoscope, 1 for grasping and 1 for cutting, is efficient but not essential.

BEZOARS

Food bezoars can occur in weight-loss surgery patients, most commonly after gastric banding.^{89,90} When they occur in patients seen after RYGB, they most commonly occur within the gastric pouch, although there are numerous case reports demonstrating their development at the jejunojejunal anastomosis.⁹¹⁻⁹³ They may form within the first month after surgery or present later with symptoms of nausea, vomiting, and dysphagia. Bezoars can be diagnosed and treated endoscopically with fragmentation and removal.⁹⁴

BLEEDING AND ANEMIA

GI bleeding in the post–bariatric surgery patient may be acute or chronic and may present as iron deficiency anemia.⁹⁵ Luminal bleeding may arise anywhere in the upper GI tract, including the excluded portion of the stomach in RYGB patients. In the early postoperative period, bleeding occurs from the anastomotic staple lines in about 1% to 4% of patients undergoing RYGB.⁹⁶ Bleeding is rare in patients undergoing LAGB with a reported incidence as low as 0.1%.^{97,98} Patients with signs or symptoms of acute or chronic bleeding should be evaluated with endoscopy. Accessing the excluded portion of the stomach and the Roux limb can be difficult and may require the use of a colonoscope or a device-assisted enteroscope.⁹⁹ When traditional approaches to access the excluded stomach and/or Roux limb in the patient with bleeding or anemia are unsuccessful, access may be gained through a surgically created gastrostomy. $^{100}\,$

Anemia may be related to deficiencies in vitamin B_{12} and iron, which are common after RYGB, with an estimated prevalence of 30% to 50%.^{101,102} The mechanisms are multifactorial. If GI bleeding is suspected as the source of iron deficiency, an appropriate workup should include endoscopic evaluation.

CHOLEDOCHOLITHIASIS AND ERCP POST-RYGB

Morbid obesity is a risk factor for cholelithiasis, and rapid weight loss is an independent and potentially compounding risk factor. Studies have noted the prevalence of gallstones to be 27% in patients planning LAGB and 14% in patients planning RYGB.¹⁰³ Gallstones form in approximately one-third of patients who did not have gallstones preoperatively, and ursodiol treatment for 6 months after surgery can reduce this risk. Cholecystectomy is required in 7% to 41% of patients after RYGB.^{104,105} Rates of choledocholithiasis after RYGB are unknown. Although ERCP usually can be performed in a routine fashion after LAGB and SG, ERCP in RYGB patients presents significant technical challenges because the length of the Roux limb is typically beyond the reach of standard forward- or sideviewing endoscopes. Nonendoscopic means of diagnosis (eg, MRCP) and therapy (eg, percutaneous transhepatic intervention) are available for the evaluation of RYGB patients with choledocholithiasis in whom endoscopic management is not practical. Case reports have demonstrated successful ERCP by using colonoscopes or enteroscopes with and without adjuncts such as Savary wires, although this is not possible in patients with long Roux limbs.¹⁰⁶ Double-balloon enteroscopy, single-balloon enteroscopy, and spiral-assisted enteroscopy have all been used with variable success in reaching the papilla, with no single modality demonstrating superiority.^{107,108} An alternative to transoral enteroscopy is laparoscopically assisted transgastric ERCP.^{109,110} Success rates are superior to those achieved with enteroscopy alone,¹¹¹ but must be performed in concert with a surgeon familiar with both the bariatric anatomy and advanced minimally invasive surgical techniques. A 15-mm trocar is placed in the left upper quadrant for the endoscope and a gastrotomy placed as far to the left of the stomach as possible; balloon-tipped trocars advanced through the gastrotomy may prevent the spillage of gastric contents. ERCP can also be done via a retrograde approach through an enterotomy in the Roux limb. In nonurgent situations, a gastrostomy tube (PEG) can be placed in the gastric remnant by using laparoscopic or radiographic techniques, and once the site matures, an ERCP may be performed through the dilated tract.¹¹² A recent case series reported the feasibility of a single procedure retrograde PEG accompanied by tract dilation via an

esophageal SEMS with subsequent antegrade ERCP in 5 RYGB patients with sphincter of Oddi dysfunction.¹¹³

WEIGHT REGAIN

Failure to lose weight or regaining weight after an initial postoperative weight loss may indicate the development of a gastrogastric fistula from staple line dehiscence, a patulous gastrojejunal anastomosis that fails to adequately restrict food intake, dilation of the gastric pouch, or behavioral recidivism by the patient. Although anatomic causes may be diagnosed by contrast radiography, confirmation or visualization by endoscopy may be preferable as subsequent therapeutic surgical options are being considered. Furthermore, some small gastrogastric fistulae can be managed endoscopically.^{66,96-101} Excessively patulous gastrojejunal anastomoses have been treated successfully with 4-quadrant endoscopic injection of sodium morrhuate into the stoma to induce scarring. In 1 small study using this method, restoration of a stomal size of ≤ 12 mm was achieved in 18 of 28 patients (64%).¹¹⁴ Endoscopic suturing devices have also been developed to reduce stoma size and gastric pouch volumes, but have not been widely adopted. Quality data regarding endoluminal approaches to stomal reduction and its resultant impact on weight management remain sparse, and these approaches cannot be recommended for widespread application at this time. Furthermore, modification to previous bariatric operations should be performed after a multidisciplinary evaluation because weight regain is very often related to lifestyle and eating behaviors.

RECOMMENDATIONS

- 1. We suggest that the decision to perform preoperative endoscopy should be individualized in patients scheduled to undergo bariatric surgery after a thorough discussion with the surgeon, taking into consideration the type of bariatric procedure performed. $\oplus \oplus \bigcirc \bigcirc$
- 2. We recommend water-soluble contrast radiography rather than endoscopy as the initial investigation in the postoperative bariatric patient suspected of having a leak or fistula. $\oplus \oplus \oplus \odot$
- 3. We recommend endoscopy as a first-line diagnostic study in the evaluation of the postoperative bariatric patient with abdominal pain, nausea, or vomiting. In the immediate postoperative period consultation with the surgeon is recommended. $\oplus \oplus \oplus \bigcirc$
- 4. We suggest endoscopic management of postoperative fistulae and leaks by an endoscopist with experience with these techniques accompanied by a treatment strategy developed in consultation with a bariatric surgeon. $\oplus OOO$
- 5. We recommend that endoscopic dilation of symptomatic stomal stenoses be planned in accordance with

the type of anastomosis created during the original bariatric operation. Generally, dilation should be limited to 15 mm and should be avoided after LAGB and VBG procedures. $\oplus \oplus \oplus \odot$

- 6. We suggest endoscopic removal of luminal surgical material from the mature gastrojejunal anastomosis in symptomatic patients. ⊕⊕○○
- 7. We suggest that the approach to ERCP in patients with RYGB should be individualized based on preprocedure imaging and the objective of the procedure. $\oplus \oplus \bigcirc \bigcirc$
- 8. We suggest that any attempt at endoscopic stoma reduction in patients with weight regain related to patulous gastrojejunal anastomoses be conducted in the multidisciplinary weight management setting because there are sparse data regarding its effectiveness. ⊕⊕OO

DISCLOSURE

Dr Kothari is a proctor for Torax. Dr Stefanidis has received bonoraria from Bard and Gore. Dr Khashab is a consultant for Boston Scientific. Dr Hwang is on the speakers' bureau of Novartis, is a consultant for US Endoscopy, and has received a research grant from Olympus. Dr Saltzman is a consultant for Cook Endoscopy and Beacon Endoscopic. Dr Muthusamy is a consultant for and has received honoraria from Boston Scientific and Covidien GI Solutions. Dr Chathadi is on the speakers' bureau of Boston Scientific. All other authors disclosed no financial relationships relevant to this article.

Abbreviations: BMI, body mass index; LAGB, laparoscopic adjustable gastric band; RYGB, Roux-en-Y gastrojejunal bypass; SEMS, self-expandable metal stent; SG, sleeve gastrectomy; VBG, vertical banded gastroplasty.

REFERENCES

- 1. Guyatt G, Oxman AD, Akl EA, et al. GRADE guidelines: Introduction-GRADE evidence profiles and summary of findings tables. J Clin Epidemiol 2011;64:383-94.
- 2. Anderson MA, Gan SI, Fanelli RD, et al. Role of endoscopy in the bariatric surgery patient. Gastrointest Endosc 2008;68:1-10.
- Kethu SR, Banerjee S, Barth BA, et al. Endoluminal bariatric techniques. Gastrointest Endosc 2012;76:1-7.
- 4. Flegal KM, Carroll MD, Ogden CL, et al. Prevalence and trends in obesity among US adults, 1999-2008. JAMA 2010;303:235-41.
- Finkelstein EA, Khavjou OA, Thompson H, et al. Obesity and severe obesity forecasts through 2030. Am J Prev Med 2012;42:563-70.
- Adams KF, Schatzkin A, Harris TB, et al. Overweight, obesity, and mortality in a large prospective cohort of persons 0 to 71 years old. N Engl J Med 2006;355:763-78.
- 7. Zhang C, Rexrode KM, van Dam RM, et al. Abdominal obesity and the risk of all-cause, cardiovascular, and cancer mortality: sixteen years of follow-up in US women. Circulation 2008;117:1658-67.
- 8. Reis JP, Araneta MR, Wingard DL, et al. Overall obesity and abdominal adiposity as predictors of mortality in u.s. White and black adults. Ann Epidemiol 2009;19:134-42.
- McTigue K, Larson JC, Valoski A, et al. Mortality and cardiac and vascular outcomes in extremely obese women. JAMA 2006;296:79-86.

- Pischon T, Boeing H, Hoffmann K, et al. General and abdominal adiposity and risk of death in Europe. N Engl J Med 2008;359:2105-20.
- Whitlock G, Lewington S, Sherliker P, et al. Body-mass index and cause-specific mortality in 900 000 adults: collaborative analyses of 57 prospective studies. Lancet 2009;373:1083-96.
- 12. Bray GA. The missing link lose weight, live longer. N Engl J Med 2007;357:818-20.
- Adams TD, Gress RE, Smith SC, et al. Long-term mortality after gastric bypass surgery. N Engl J Med 2007;357:753-61.
- Sjostrom L, Narbro K, Sjostrom CD, et al. Effects of bariatric surgery on mortality in Swedish obese subjects. N Engl J Med 2007;357:741-52.
- NIH conference. Gastrointestinal surgery for severe obesity. Consensus Development Conference Panel. Ann Intern Med 1991;115:956-61.
- ASMBS Clinical Issues Committee. Bariatric surgery in class I obesity (body mass index 30-35 kg/m²). Surg Obes Relat Dis 2013;9:e1-10.
- Feitoza AB, Baron TH. Endoscopy and ERCP in the setting of previous upper GI tract surgery. Part I: reconstruction without alteration of pancreaticobiliary anatomy. Gastrointest Endosc 2001;54:743-9.
- Hampel H, Abraham NS, El-Serag HB. Meta-analysis: obesity and the risk for gastroesophageal reflux disease and its complications. Ann Intern Med 2005;143:199-211.
- Korenkov M, Sauerland S, Shah S, et al. Is routine preoperative upper endoscopy in gastric banding patients really necessary? Obes Surg 2006;16:45-7.
- Zeni TM, Frantzides CT, Mahr C, et al. Value of preoperative upper endoscopy in patients undergoing laparoscopic gastric bypass. Obes Surg 2006;16:142-6.
- Loewen M, Giovanni J, Barba C. Screening endoscopy before bariatric surgery: a series of 448 patients. Surg Obes Relat Dis 2008;4:709-12.
- Mong C, Van Dam J, Morton J, et al. Preoperative endoscopic screening for laparoscopic Roux-en-Y gastric bypass has a low yield for anatomic findings. Obes Surg 2008;18:1067-73.
- **23.** Frigg A, Peterli R, Zynamon A, et al. Radiologic and endoscopic evaluation for laparoscopic adjustable gastric banding: preoperative and follow-up. Obes Surg 2001;11:594-9.
- 24. Dolan K, Finch R, Fielding G. Laparoscopic gastric banding and crural repair in the obese patient with a hiatal hernia. Obes Surg 2003;13: 772-5.
- 25. Erim T, Cruz-Correa MR, Szomstein S, et al. Prevalence of Helicobacter pylori seropositivity among patients undergoing bariatric surgery: a preliminary study. World J Surg 2008;32:2021-5.
- Verma S, Sharma D, Kanwar P, et al. Prevalence of Helicobacter pylori infection in bariatric patients: a histologic assessment. Surg Obes Relat Dis 2013;9:679-85.
- Rasmussen JJ, Fuller W, Ali MR. Marginal ulceration after laparoscopic gastric bypass: an analysis of predisposing factors in 260 patients. Surg Endosc 2007;21:1090-4.
- Hartin CW Jr, ReMine DS, Lucktong TA. Preoperative bariatric screening and treatment of Helicobacter pylori. Surg Endosc 2009;23:2531-4.
- 29. Papasavas PK, Gagne DJ, Donnelly PE, et al. Prevalence of Helicobacter pylori infection and value of preoperative testing and treatment in patients undergoing laparoscopic Roux-en-Y gastric bypass. Surg Obes Relat Dis 2008;4:383-8.
- Almazeedi S, Al-Sabah S, Alshammari D, et al. The impact of Helicobacter pylori on the complications of lapaoscopic sleeve gastrectomy. Obes Surg 2014;24:412-5.
- **31.** Kurian M, Sultan S, Garg K, et al. Evaluating gastric erosion in band management: an algorithm for stratification of risk. Surg Obes Relat Dis 2010;6:386-9.
- **32.** Lee JK, Van Dam J, Morton JM, et al. Endoscopy is accurate, safe, and effective in the assessment and management of complications following gastric bypass surgery. Am J Gastroenterol 2009;104: 575-82; quiz 83.
- Wilson JA, Romagnuolo J, Byrne TK, et al. Predictors of endoscopic findings after Roux-en-Y gastric bypass. Am J Gastroenterol 2006; 101:2194-9.

- 34. Di Francesco V, Baggio E, Mastromauro M, et al. Obesity and gastroesophageal acid reflux: physiopathological mechanisms and role of gastric bariatric surgery. Obes Surg 2004;14:1095-102.
- Foster A, Richards WO, McDowell J, et al. Gastrointestinal symptoms are more intense in morbidly obese patients. Surg Endosc 2003;17:1766-8.
- **36.** Klaus A, Gruber I, Wetscher G, et al. Prevalent esophageal body motility disorders underlie aggravation of GERD symptoms in morbidly obese patients following adjustable gastric banding. Arch Surg 2006;141:247-51.
- Nelson LG, Gonzalez R, Haines K, et al. Amelioration of gastroesophageal reflux symptoms following Roux-en-Y gastric bypass for clinically significant obesity. Am Surg 2005;71:950-3; discussion 953-4.
- Cobey F, Oelschlager B. Complete regression of Barrett's esophagus after Roux-en-Y gastric bypass. Obes Surg 2005;15:710-2.
- **39.** Suter M, Dorta G, Giusti V, et al. Gastric banding interferes with esophageal motility and gastroesophageal reflux. Arch Surg 2005; 140:639-43.
- 40. Westling A, Bjurling K, Ohrvall M, et al. Silicone-adjustable gastric banding: disappointing results. Obes Surg 1998;8:467-74.
- **41.** Howard DD, Caban AM, Cendan JC, et al. Gastroesophageal reflux after sleeve gastrectomy in morbidly obese patients. Surg Obes Relat Dis 2011;7:709-13.
- **42.** Soricelli E, Iossa A, Casella G, et al. Sleeve gastrectomy and crural repair in obese patients with gastroesophageal reflux disease and/or hiatal hernia. Surg Obes Relat Dis 2013;9:356-61.
- 43. Monteforte MJ, Turkelson CM. Bariatric surgery for morbid obesity. Obes Surg 2000;10:391-401.
- **44.** Padoin AV, Galvao Neto M, Moretto M, et al. Obese patients with type 2 diabetes submitted to banded gastric bypass: greater incidence of dumping syndrome. Obes Surg 2009;19:1481-4.
- 45. Pories WJ, Caro JF, Flickinger EG, et al. The control of diabetes mellitus (NIDDM) in the morbidly obese with the Greenville Gastric Bypass. Ann Surg 1987;206:316-23.
- 46. Ahn LB, Huang CS, Forse RA, et al. Crohn's disease after gastric bypass surgery for morbid obesity: is there an association? Inflamm Bowel Dis 2005;11:622-4.
- Shen B, Khan K, Ikenberry SO, et al. The role of endoscopy in the management of patients with diarrhea. Gastrointest Endosc 2010;71:887-92.
- **48.** Cherian PT, Goussous G, Ashori F, et al. Band erosion after laparoscopic gastric banding: a retrospective analysis of 865 patients over 5 years. Surg Endosc 2010;24:2031-8.
- Weiner R, Blanco-Engert R, Weiner S, et al. Outcome after laparoscopic adjustable gastric banding - 8 years experience. Obes Surg 2003;13:427-34.
- 50. Keidar A, Szold A, Carmon E, et al. Band slippage after laparoscopic adjustable gastric banding: etiology and treatment. Surg Endosc 2005;19:262-7.
- Singhal R, Bryant C, Kitchen M, et al. Band slippage and erosion after laparoscopic gastric banding: a meta-analysis. Surg Endosc 2010;24:2980-6.
- **52.** Foletto M, De Marchi F, Bernante P, et al. Late gastric pouch necrosis after Lap-Band, treated by an individualized conservative approach. Obes Surg 2005;15:1487-90.
- Iannelli A, Facchiano E, Sejor E, et al. Gastric necrosis: a rare complication of gastric banding. Obes Surg 2005;15:1211-4.
- Adam LA, Silva RG Jr, Rizk M, et al. Endoscopic argon plasma coagulation of Marlex mesh erosion after vertical-banded gastroplasty. Gastrointest Endosc 2007;65:337-40.
- 55. Evans JA, Williams NN, Chan EP, et al. Endoscopic removal of eroded bands in vertical banded gastroplasty: a novel use of endoscopic scissors (with video). Gastrointest Endosc 2006;64:801-4.
- **56.** El-Hayak K, Timratana P, Brethauer SA, et al. Complete endoscopic/ transgastric retrieval of eroded gastric band: description of a novel technique and review of the literature. Surg Endoc 2013;27: 2974-9.
- Azagury DE, Abu Dayyeh BK, Greenwalt IT, et al. Marginal ulceration after Roux-en-Y gastric bypass surgery: characteristics, risk factors, treatment, and outcomes. Endoscopy 2011;43:950-4.

- El-Hayek K, Timratana P, Shimizu H, et al. Marginal ulcer after Rouxen-Y gastric bypass: what have we really learned? Surg Endosc 2012;26:2789-96.
- 59. MacLean LD, Rhode BM, Nohr C, et al. Stomal ulcer after gastric bypass. J Am Coll Surg 1997;185:1-7.
- **60.** Carrodeguas L, Szomstein S, Soto F, et al. Management of gastrogastric fistulas after divided Roux-en-Y gastric bypass surgery for morbid obesity: analysis of 1,292 consecutive patients and review of literature. Surg Obes Relat Dis 2005;1:467-74.
- **61.** Filho AJ, Kondo W, Nassif LS, et al. Gastrogastric fistula: a possible complication of Roux-en-Y gastric bypass. JSLS 2006;10:326-31.
- **62.** Gould JC, Garren MJ, Starling JR. Lessons learned from the first 100 cases in a new minimally invasive bariatric surgery program. Obes Surg 2004;14:618-25.
- **63.** Gumbs AA, Duffy AJ, Bell RL. Management of gastrogastric fistula after laparoscopic Roux-en-Y gastric bypass. Surg Obes Relat Dis 2006;2:117-21.
- **64.** Carucci LR, Turner MA, Conklin RC, et al. Roux-en-Y gastric bypass surgery for morbid obesity: evaluation of postoperative extraluminal leaks with upper gastrointestinal series. Radiology 2006;238:119-27.
- 65. Gonzalez R, Sarr MG, Smith CD, et al. Diagnosis and contemporary management of anastomotic leaks after gastric bypass for obesity. J Am Coll Surg 2007;204:47-55.
- 66. Eisendrath P, Cremer M, Himpens J, et al. Endotherapy including temporary stenting of fistulas of the upper gastrointestinal tract after laparoscopic bariatric surgery. Endoscopy 2007;39:625-30.
- Merrifield BF, Lautz D, Thompson CC. Endoscopic repair of gastric leaks after Roux-en-Y gastric bypass: a less invasive approach. Gastrointest Endosc 2006;63:710-4.
- **68.** Brolin RE, Lin JM. Treatment of gastric leaks after Roux-en-Y gastric bypass: a paradigm shift. Surg Obes Relat Dis 2013;9:229-33.
- 69. Spyropoulos C, Argentou MI, Petsas T, et al. Management of gastrointestinal leaks after surgery for clinically severe obesity. Surg Obes Relat Dis 2012;8:609-15.
- Evans JA, Branch MS, Pryor AD, et al. Endoscopic closure of a gastrojejunal anastomotic leak (with video). Gastrointest Endosc 2007;66:1225-6.
- Papavramidis ST, Eleftheriadis EE, Papavramidis TS, et al. Endoscopic management of gastrocutaneous fistula after bariatric surgery by using a fibrin sealant. Gastrointest Endosc 2004;59:296-300.
- 72. Fukumoto R, Orlina J, McGinty J, et al. Use of Polyflex stents in treatment of acute esophageal and gastric leaks after bariatric surgery. Surg Obes Relat Dis 2007;3:68-71; discussion 72.
- 73. Kriwanek S, Ott N, Ali-Abdullah S, et al. Treatment of gastro-jejunal leakage and fistulization after gastric bypass with coated selfexpanding stents. Obes Surg 2006;16:1669-74.
- 74. Salinas A, Baptista A, Santiago E, et al. Self-expandable metal stents to treat gastric leaks. Surg Obes Relat Dis 2006;2:570-2.
- Roberts KE, Duffy AJ, Bell RL. Laparoscopic transgastric repair of a gastrogastric fistula after gastric bypass: a novel technique. Surg Innov 2007;14:18-23.
- Torres-Villalobos G, Leslie D, Kellogg T, et al. A new approach for treatment of gastro-gastric fistula after gastric bypass. Obes Surg 2007;17:242-6.
- 77. Carrodeguas L, Szomstein S, Zundel N, et al. Gastrojejunal anastomotic strictures following laparoscopic Roux-en-Y gastric bypass surgery: analysis of 1291 patients. Surg Obes Relat Dis 2006;2:92-7.
- Messmer JM, Wolper JC, Sugerman HJ. Stomal disruption in gastric partition in morbid obesity (comparison of radiographic and endoscopic diagnosis). Am J Gastroenterol 1984;79:603-5.
- 79. Podnos YD, Jimenez JC, Wilson SE, et al. Complications after laparoscopic gastric bypass: a review of 3464 cases. Arch Surg 2003;138:957-61.
- Sanyal AJ, Sugerman HJ, Kellum JM, et al. Stomal complications of gastric bypass: incidence and outcome of therapy. Am J Gastroenterol 1992;87:1165-9.
- **81.** Escalona A, Devaud N, Boza C, et al. Gastrojejunal anastomotic stricture after Roux-en-Y gastric bypass: ambulatory management with the Savary-Gilliard dilator. Surg Endosc 2007;21:765-8.

- 82. Peifer KJ, Shiels AJ, Azar R, et al. Successful endoscopic management of gastrojejunal anastomotic strictures after Roux-en-Y gastric bypass. Gastrointest Endosc 2007;66:248-52.
- Go MR, Muscarella P 2nd, Needleman BJ, et al. Endoscopic management of stomal stenosis after Roux-en-Y gastric bypass. Surg Endosc 2004;18:56-9.
- Hwang RF, Swartz DE, Felix EL. Causes of small bowel obstruction after laparoscopic gastric bypass. Surg Endosc 2004;18:1631-5.
- **85.** Wetter A. Role of endoscopy after Roux-en-Y gastric bypass surgery. Gastrointest Endosc 2007;66:253-5.
- Parikh A, Alley JB, Peterson RM, et al. Management options for symptomatic stenosis after laparoscopic vertical sleeve gastrectomy in the morbidly obese. Surg Endosc 2012;26:738-46.
- 87. Ryou M, Mogabgab O, Lautz DB, et al. Endoscopic foreign body removal for treatment of chronic abdominal pain in patients after Roux-en-Y gastric bypass. Surg Obes Relat Dis 2010;6:526-31.
- Yu S, Jastrow K, Clapp B, et al. Foreign material erosion after laparoscopic Roux-en-Y gastric bypass: findings and treatment. Surg Endosc 2007;21:1216-20.
- **89.** Parameswaran R, Ferrando J, Sigurdsson A. Gastric bezoar complicating laparoscopic adjustable gastric banding with band slippage. Obes Surg 2006;16:1683-4.
- **90.** Veronelli A, Ranieri R, Laneri M, et al. Gastric bezoars after adjustable gastric banding. Obes Surg 2004;14:796-7.
- **91.** Powers WF, Miles DR. Phytobezoar causing small bowel obstruction seven years after laparoscopic Roux-en-Y gastric bypass. Surg Obes Relat Dis 2011;7:e3-5.
- **92.** Roy M, Fendrich I, Li J, et al. Treatment option in patient presenting with small bowel obstruction from phytobezoar at the jejunojejunal anastomosis after Roux-en-Y gastric bypass. Surg Laparosc Endosc Percutan Tech 2012;22:e243-5.
- **93.** Sarhan M, Shyamali B, Fakulujo A, et al. Jejunal Bezoar causing obstruction after laparoscopic Roux-en-Y gastric bypass. JSLS 2010;14:592-5.
- 94. Pinto D, Carrodeguas L, Soto F, et al. Gastric bezoar after laparoscopic Roux-en-Y gastric bypass. Obes Surg 2006;16:365-8.
- Buchwald H, Avidor Y, Braunwald E, et al. Bariatric surgery: a systematic review and meta-analysis. JAMA 2004;292:1724-37.
- Nguyen NT, Longoria M, Chalifoux S, et al. Gastrointestinal hemorrhage after laparoscopic gastric bypass. Obes Surg 2004;14:1308-12.
- **97.** Biertho L, Steffen R, Ricklin T, et al. Laparoscopic gastric bypass versus laparoscopic adjustable gastric banding: a comparative study of 1,200 cases. J Am Coll Surg 2003;197:536-44.
- Rao AD, Ramalingam G. Exsanguinating hemorrhage following gastric erosion after laparoscopic adjustable gastric banding. Obes Surg 2006;16:1675-8.
- 99. Sakai P, Kuga R, Safatle-Ribeiro AV, et al. Is it feasible to reach the bypassed stomach after Roux-en-Y gastric bypass for morbid obesity? The use of the double-balloon enteroscope. Endoscopy 2005;37:566-9.
- 100. Sundbom M, Nyman R, Hedenstrom H, et al. Investigation of the excluded stomach after Roux-en-Y gastric bypass. Obes Surg 2001;11:25-7.
- 101. Amaral JF, Thompson WR, Caldwell MD, et al. Prospective hematologic evaluation of gastric exclusion surgery for morbid obesity. Ann Surg 1985;201:186-93.
- **102.** Halverson JD. Micronutrient deficiencies after gastric bypass for morbid obesity. Am Surg 1986;52:594-8.
- 103. Villegas L, Schneider B, Provost D, et al. Is routine cholecystectomy required during laparoscopic gastric bypass? Obes Surg 2004;14:206-11.
- **104.** Puzziferri N, Austrheim-Smith IT, Wolfe BM, et al. Three-year follow-up of a prospective randomized trial comparing laparoscopic versus open gastric bypass. Ann Surg 2006;243:181-8.
- **105.** Wudel LJ Jr, Wright JK, Debelak JP, et al. Prevention of gallstone formation in morbidly obese patients undergoing rapid weight loss: results of a randomized controlled pilot study. J Surg Res 2002;102:50-6.

- 106. Wright BE, Cass OW, Freeman ML. ERCP in patients with long-limb Roux-en-Y gastrojejunostomy and intact papilla. Gastrointest Endosc 2002;56:225-32.
- 107. Lennon AM, Kapoor S, Khashab M, et al. Spiral assisted ERCP is equivalent to single balloon assisted ERCP in patients with Roux-en-Y anatomy. Dig Dis Sci 2012;57:1391-8.
- 108. Shah RJ, Smolkin M, Yen R, et al. A multicenter, U.S. experience of single-balloon, double-balloon, and rotational overtubeassisted enteroscopy ERCP in patients with surgically altered pancreaticobiliary anatomy (with video). Gastrointest Endosc 2013;77: 593-600.
- 109. Ceppa FA, Gagne DJ, Papasavas PK, et al. Laparoscopic transgastric endoscopy after Roux-en-Y gastric bypass. Surg Obes Relat Dis 2007;3:21-4.
- 110. Martinez J, Guerrero L, Byers P, et al. Endoscopic retrograde cholangiopancreatography and gastroduodenoscopy after Roux-en-Y gastric bypass. Surg Endosc 2006;20:1548-50.
- 111. Schreiner MA, Chang L, Gluck M, et al. Laparoscopy-assisted versus balloon enteroscopy-assisted ERCP in bariatric post-Roux-en-Y gastric bypass patients. Gastrointest Endosc 2012;75:748-56.
- 112. Tekola B, Wang AY, Ramanath M, et al. Percutaneous gastrostomy tube placement to perform transgastrostomy endoscopic retrograde cholangiopancreaticography in patients with Roux-en-Y anatomy. Dig Dis Sci 2011;56:3364-9.
- 113. Law R, Wong Kee Song LM, Petersen BT, et al. Single-session ERCP in patients with previous Roux-en-Y gastric bypass using transprosthetic endoscopic therapy: a case series. Endoscopy 2013;45:671-5.
- 114. Catalano MF, Rudic G, Anderson AJ, et al. Weight gain after bariatric surgery as a result of a large gastric stoma: endotherapy with sodium morrhuate may prevent the need for surgical revision. Gastrointest Endosc 2007;66:240-5.

Prepared by:

ASGE STANDARDS OF PRACTICE COMMITTEE John A. Evans, MD V. Raman Muthusamy, MD Ruben D. Acosta, MD David H. Bruining, MD Vinay Chandrasekhara, MD Krishnavel V. Chathadi, MD Mohamad A. Eloubeidi, MD Robert D. Fanelli, MD, SAGES Representative Ashley L. Faulx, MD Lisa Fonkalsrud, BSN, RN, SGNA Representative Mouen A. Khashab, MD Jenifer R. Lightdale, MD, MPH Shabana F. Pasha, MD John R. Saltzman, MD Aasma Shaukat, MD, MPH Amy Wang, MD Dimitrios Stefanidis, MD, SAGES Representative William S. Richardson, MD, SAGES Representative Shanu N. Kothari, MD, ASMBS Representative Brooks D. Cash, MD, Chair

This document was developed by the ASGE Standards of Practice Committee. This document was reviewed and approved by the governing boards of the American Society for Gastrointestinal Endoscopy, the American Society of Metabolic and Bariatric Surgery, and the Society of American Gastrointestinal and Endoscopic Surgeons.

This article is being published jointly in *Gastrointestinal Endoscopy, Surgery* for Obesity and Related Diseases, and Surgical Endoscopy.